2/6

Fig. 2

MYOCARDIUM TISSUE STRUCTURE 105



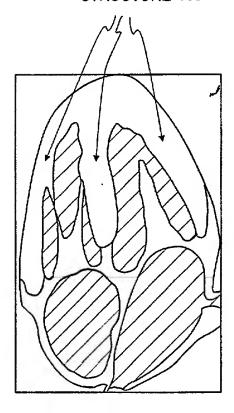

APICAL 4-CHAMBER VIEW OF HEART

+

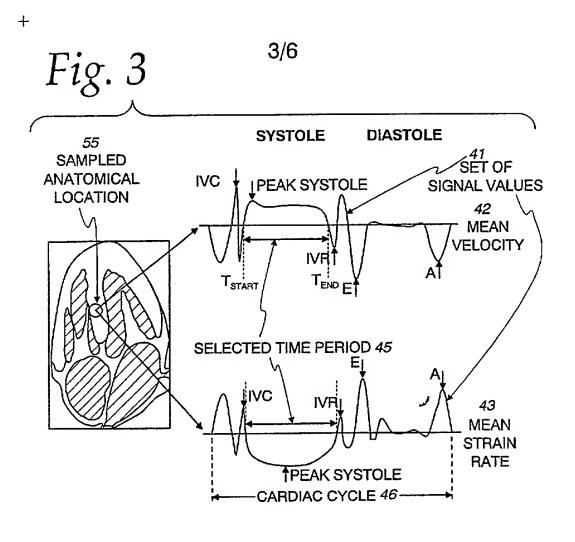

Fig. 4



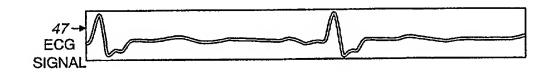

•



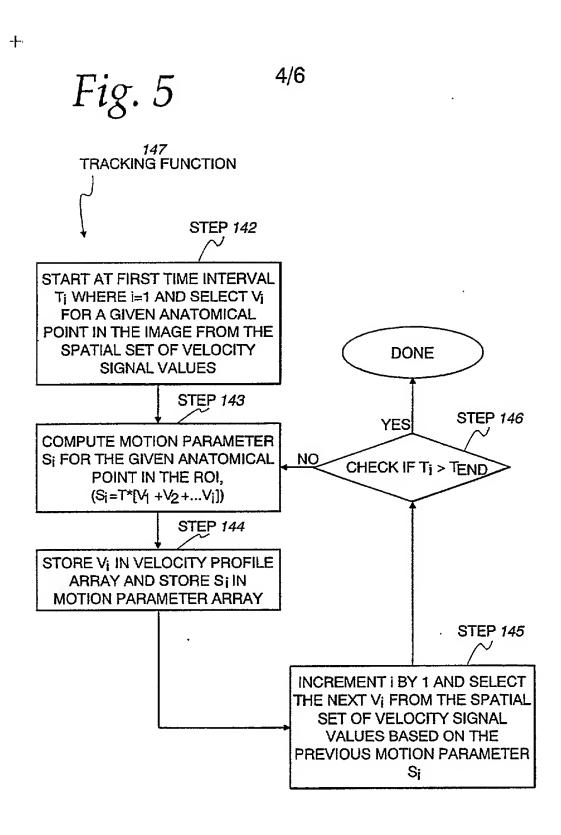

APP_ID=10064085



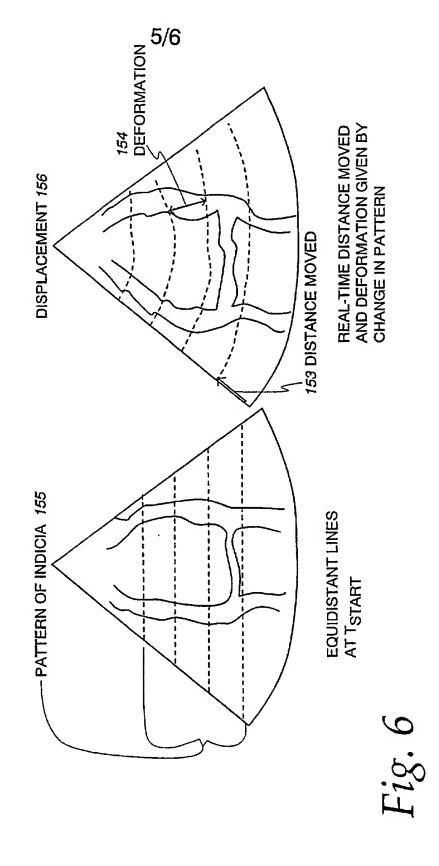

APP_ID=10064085

+

等物性毛髓炎系统 经线线电影 (\$P\$ 16 0 0 16 0 16 00 16 0 0 16 0

+

Fig. 7



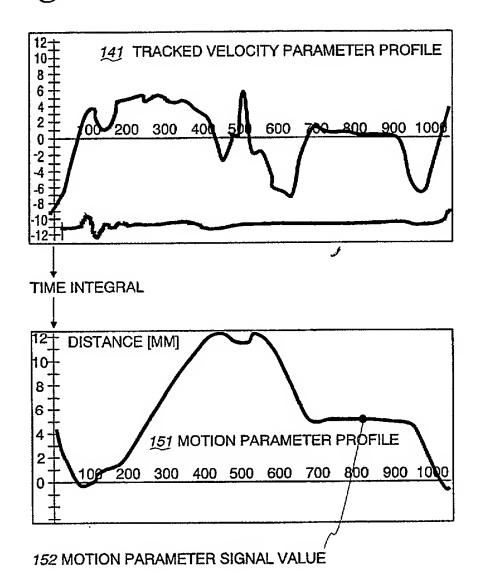

+